CT image showing small bowel feces sign:



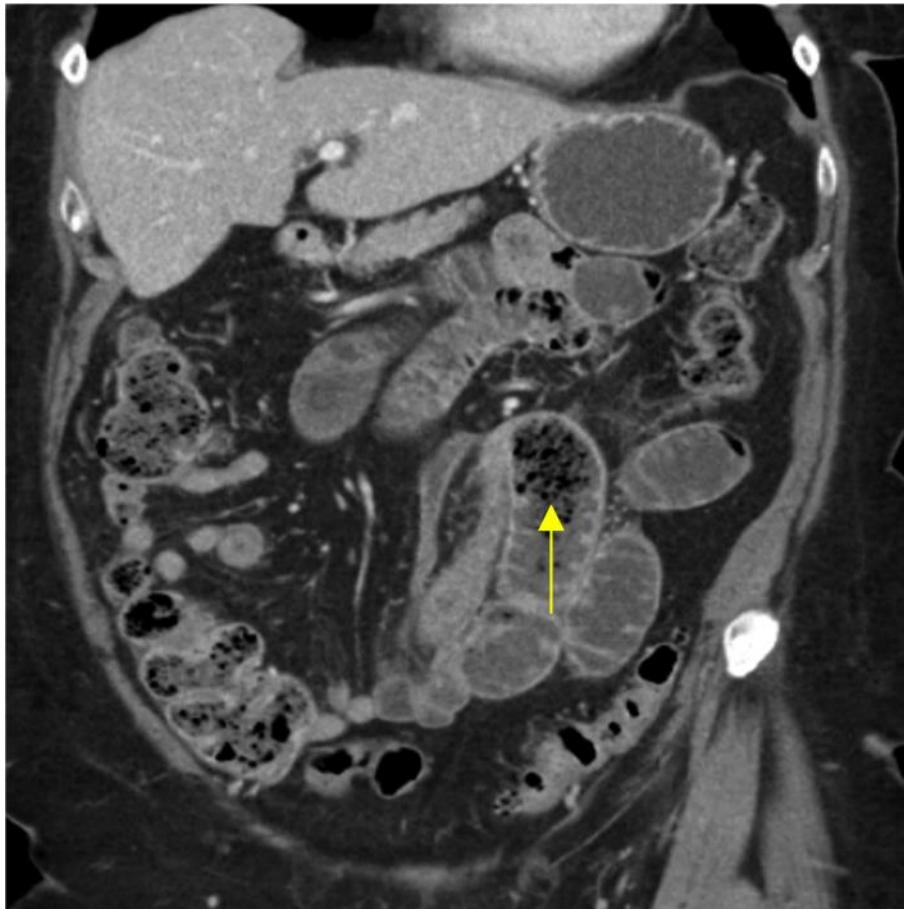

References to selected papers:

Mucha P. Small Intestinal Obstruction. *Surg Clin NA* 1987; 67(3):597-620.

Sarr MG, Bulkley GB, Zuidema GD. Preoperative Recognition of Intestinal Strangulation. *AJS* 1983; 145(1):176-182.

Zielinski MD, Eiken PW, Bannon MP, et al. Small Bowel Obstruction—Who Needs an Operation? A Multivariate Prediction Model. *W J Surg* 2010. 34(5):910-919.

Zielinski MD, Eiken PW, Heller SF, et al. Prospective Observational Validation of a Multivariate Small Bowel Obstruction Model to Predict the Need for Operative Intervention. *JACS* 2011 Jun;212(6):1068-76.